Material report: A case report on human skeletal remains suggesting the penis removal in the Edo period

Kazuhiro Sakaue

Department of Anthropology, National Museum of Nature and Science 4–1–1 Amakubo, Tsukuba-city, Ibaraki Prefecture 300–0005, Japan E-mail: k-sakaue@kahaku.go.jp

Abstract This paper reports on a specific sharp force trauma observed in skeletons of the Edo period. A cut mark can be recognized at the inferior margin of the pubic symphysis and on the posterior surface of the left innominate bone of "No. 583" excavated from the Shyoken-ji site. The morphological features of this cut mark suggest that this individual suffered the removal of his penis. Some historical reports show the existence of penis removal in the Edo period. This is the first report strongly suggesting the penis removal in Japanese skeletal remains. **Key words**: Edo, cut mark, sharp force trauma, penis removal

Introduction

This paper reports on a specific sharp force trauma observed in skeletons of the Edo period. There are some reports about some sharp force traumas, which reveal historical and cultural traditions in ancient Japanese (Morimoto, 1987; Morimoto and Hirata, 1992; Sakaue, 2010). However, the position and direction of the cut mark reported here were very unusual, and different from any of those described in the previous studies.

Material

The human skeletal remains with unique sharp force trauma is stored at the National Museum of Nature and Science as "No. 583" of the Shyokenji site, which was excavated at 24, Nangen-cho, Shinjuku-ku, Tokyo in 2003 (Taisei Engineering Co., Ltd, 2005). This individual was buried in a circular wooden coffin (*Hayaoke*), which means this individual is thought to be a townsman or samurai of the lower class in the city of Edo (Tanigawa, 2004; Sakaue, 2012). The preservation of "No. 583" is relatively good, as shown in Figures 1–2. The sex of this individual was estimated as male, diagnosed by the narrow greater sciatic notch of the innominate bone and prominent supraorbital ridge and mastoid process of the skull. The age-at-death was estimated as 30–50 years old because of the macroscopic disappearance of the epiphyseal lines of the clavicle, no appearance of degenerative change in the vertebral body, and the pubic symphysis showing the morphological characteristics of Phase 4 in the Suchey–Brooks system (Brooks and Suchey, 1990).

The skull measurements of this individual are shown in Table 1. The morphological features of this skull were a relatively narrow and long face, a prominent high-bridged nose and a weak alveolar prognathism. In order to elucidate the characteristics of the skull of this individual, principal component analysis on a correlation matrix was performed with 186 male skulls of the Edo period, including 5 of the "daimyo (territorial lords)," 131 of townsmen of the Middle to Late Edo period, and 50 of "samurai" of the middlelate Edo (Sakaue, 2012). This statistical analysis was carried out with SYSTAT 13 (Systat Software Inc., 2009). The scatter plots of the second and third principal component scores are presented in Figure 3. In this plot, No. 583 (black

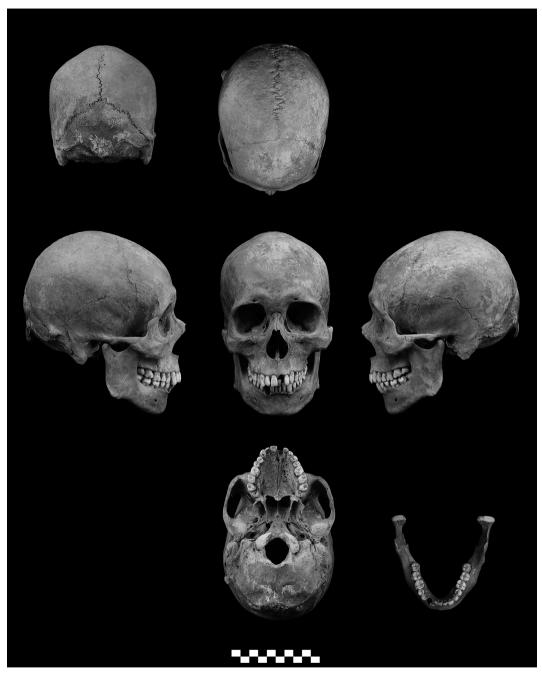

Fig. 1. Photographs of the skull of No. 583.

star) was an outlier for the townsmen and samurai. However, interestingly, this individual located close to the daimyo. This finding indicated that No. 583 might have had distinctive facial characteristics among the townsmen of the city of Edo.

The other notable features of this individual were a cervical rib rising from the seventh cervical vertebra (Figure 2) and that the number of thoracic vertebrae was 11. In Japanese, the fre-

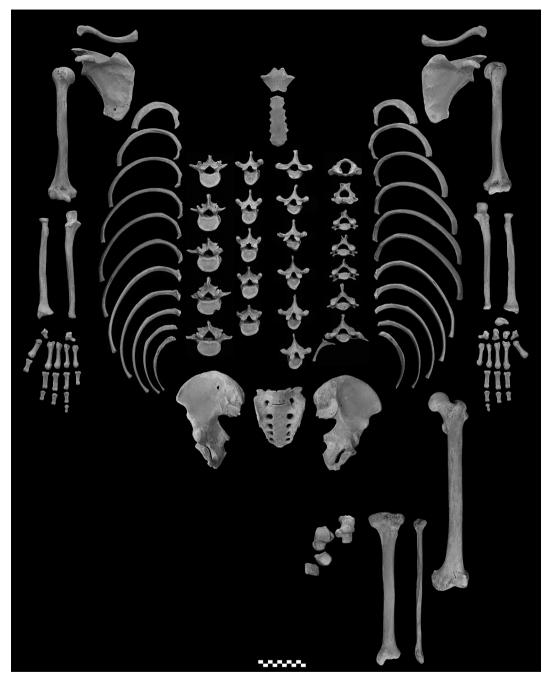

Fig. 2. Photographs of the postcranial bones of No. 583.

quency of individuals with cervical ribs is 2.0% (4 out of 200) (Matsui, 1942), and those with 11 thoracic vertebrae is 0.8% (2 out of 246) (Take-uchi, 1980). This abnormality may be related to no facet for 1st and 2nd costal cartiladges in the

manubrium of sternum in this individual.

Description

A cut mark on this individual can be recog-

K. Sakaue

		Male					
Martin No.	Variables	No.583	Hayaoke (N = 131)		Kamekan (N = 50)		
			Mean	S.D.	Mean	S.D.	
1	Maximum length	170.2	181.5	6.4	177.4	6.1	
5	Basion-Nasion length	97.9	101.8	4.5	99.9	4.2	
7	Foramen magnum length	31.7	35.8	2.2	35.3	2.4	
8	Maximum breadth	127.2	138.5	4.5	141.3	5.3	
9	Least frontal breadth	88.0	93.5	4.2	94.4	4.9	
10	Maximum frontal breadth	106.0	114.7	4.2	117.2	5.4	
11	Biauricular breadth	113.4	126.0	4.3	125.0	4.3	
12		114.9	108.5	4.6	108.2	5.2	
13	Mastoid width	99.1	103.2	4.7	102.2	4.8	
14		63.4	68.7	3.5	69.7	4.0	
16		26.5	29.6	2.0	29.9	2.2	
17	Basion-Bregma height	130.4	136.2	4.7	138.0	5.7	
23	Horizontal circumference	481.5	518.2	13.9	514.9	13.0	
24	Transverse arc	295.5	312.8	9.4	321.0	11.7	
25	Total sagittal arc	353.0	370.4	13.3	370.2	12.5	
26	Frontal sagittal arc	118.5	125.9	5.7	126.9	5.3	
27	Parietal sagittal arc	125.0	126.3	8.1	125.7	8.3	
28	Occipital sagittal arc	109.5	118.2	8.3	117.7	5.4	
29	Frontal sagittal chord	106.8	110.6	4.4	110.8	4.4	
30	Parietal sagittal chord	110.0	112.7	6.4	112.2	6.5	
31	Occipital sagittal chord	87.7	98.4	5.3	99.3	4.1	
40	Basion-Prosthion length	97.8	99.3	4.9	96.0	6.0	
43	Outer biorbital breadth	102.2	104.7	4.0	104.0	4.0	
43a	Bifrontal breadth	94.8	97.3	4.0	96.8	3.7	
	Nasion subtence (calculated)	13.4	14.1	2.4	14.5	3.1	
44		95.7	97.9	3.8	97.3	3.7	
45	50	127.5	134.9	4.5	133.1	5.1	
46		92.7	99.9	4.7	97.3	5.0	
46b		95.7 23.8	99.9 22.7	4.7 3.3	97.6 23.9	4.9 2.9	
48	Subspinale subtence (calculated)	23.8 72.4	72.2	3.3 4.2	23.9 73.7	2.9	
48 48H	Upper facial height	68.4	68.3	4.2	69.9	3.5	
48H 48d		22.8	24.3	2.5	23.7	2.5	
	Interorbital breadth	17.0	24.5	2.3	20.7	2.3	
49a 50	Anterior interorbital breadth	14.0	16.9	2.0	16.9	2.1	
51	Orbital breadth	43.6	43.3	2.0	43.4	1.8	
52	Orbital height	34.2	34.1	1.9	35.6	1.9	
54	nasal breadth	24.6	25.6	1.9	24.5	1.7	
55	nasal height	52.7	52.3	3.1	53.6	2.6	
56	Length of nasal bone	23.6	24.4	2.8	24.9	3.0	
57	Least nasal breadth	6.2	7.3	1.6	7.2	2.0	
57(1)	Maximum breadth of nasal bone	14.0	18.2	1.9	17.7	1.6	
- / (-)	Nasal subtense (calculated)	3.2	2.5	1.0	2.6	1.1	
60	External palate length	53.8	52.3	3.0	50.4	3.5	
61	External palate breadth	67.1	65.7	3.8	65.5	3.8	
62	Internal palate length	45.0	45.5	2.7	44.7	2.7	
63	Internal palate breadth	45.3	40.7	3.3	39.5	3.3	
65	Bicondylar breadth	109.7	121.6	5.7	120.8	5.8	
65(1)	Bicoronoid breadth	92.1	97.4	4.8	98.1	5.2	
66	Bigonial breadth	99.1	100.2	5.8	98.9	5.9	
67	Bimental breadth	48.6	47.5	2.5	47.4	2.5	
68	Projective length of mandible	63.0	70.7	5.0	69.8	4.9	
69	Height of mandibular symphysis	34.0	35.6	3.2	36.0	3.1	
69(1)	Mandibular body height	30.7	31.6	2.7	32.1	2.4	
69(2)	Mandibular body height at M2	25.7	26.8	2.5	26.5	2.7	
69(3)	Mandibular body breadth	14.5	13.2	1.4	12.5	1.4	

Table 1. cranial measurements and Indexes of No. 583

Martin No.	Variables	Male					
		No.583	Hayaoke (N = 131)		Kamekan (N = 50)		
			Mean	S.D.	Mean	S.D.	
69b	Mandibular body breadth at M2	16.5	17.1	1.6	16.6	1.3	
70	Height of mandibular ramus	66.5	64.9	4.4	64.8	4.3	
71a	Minimum width of ramus	34.3	34.7	3.3	32.4	2.6	
71(1)	Condylo-cornoid breadth	35.8	36.2	3.2	33.4	3.9	
~ /	Mandibular condyle breadth	19.2	20.7	2.0	20.6	1.9	
72	Total profile angle	84.3	83.3	3.1	84.4	3.6	
74	Alveolar profile angle	74.6	64.8	6.3	67.5	6.7	
75	Profile angle of nasal bone	45.3	63.4	6.0	62.2	5.5	
79	Mandibular angle	127.2	124.5	6.9	126.5	6.9	
8/1	Cranial index	0.75	0.76	0.03	0.80	0.04	
17/1	Index	0.77	0.75	0.03	0.78	0.03	
17/8	Index	1.03	0.98	0.04	0.98	0.04	
(1+8+17)/3	Modulus	142.6	152.03	3.54	152.24	4.09	
9/10	Index	0.83	0.82	0.03	0.81	0.03	
9/8	Index	0.69	0.68	0.03	0.67	0.04	
8/12	Index	1.11	1.28	0.05	1.31	0.06	
40/5	Index	1.00	0.98	0.04	0.96	0.05	
16/7	Index	0.84	0.83	0.06	0.85	0.06	
27/26	Index	1.06	1.00	0.07	0.99	0.0	
28/26	Index	0.92	0.94	0.08	0.93	0.00	
29/26	Index	0.90	0.88	0.02	0.87	0.02	
30/27	Index	0.88	0.89	0.02	0.89	0.03	
31/28	Index	0.80	0.83	0.03	0.84	0.02	
43/8	Index	0.80	0.76	0.03	0.74	0.03	
46/45	Index	0.73	0.74	0.03	0.73	0.02	
48/45	Index	0.57	0.54	0.03	0.55	0.03	
48/46	Index	0.78	0.72	0.04	0.76	0.04	
9/45	Index	0.69	0.69	0.03	0.71	0.03	
45/8	Index	1.00	0.07	0.04	0.94	0.04	
50/44	Index	0.15	0.17	0.04	0.17	0.02	
52/51	Index	0.78	0.79	0.02	0.82	0.02	
54/55	Index	0.47	0.49	0.04	0.82	0.03	
54/55(1)	Index	0.71	0.49	0.10	0.40	0.02	
57/57(1)	Index	0.45	0.87	0.10	0.41	0.00	
61/60	Index	1.25	1.26	0.09	1.30	0.10	
63/62	Index	1.23	0.90	0.08	0.87	0.10	
68/65	Index	0.57	0.90	0.08	0.87	0.10	
69(3)/69(1)	Index	0.37	0.38	0.04	0.38	0.0	
69b/69(1)	Index	0.47	0.42	0.05		0.03	
71/70	Index	0.64	0.64	0.07	0.63 0.50	0.08	
	Frontal index of flatness	0.14	0.14	0.02	0.15	0.03	
	Zygomatic index of flatness	0.23	0.23	0.03	0.25	0.03	
	Simotic index	0.51	0.34	0.12	0.37	0.13	

Table 1. Continued

"Hayaoke" and "Kamekan" data were cited from Sakaue (2012)

nized at the inferior margin of the pubic symphysis in the left innominate bone (Figure 4). This defect has the same color as the surface of the surrounding bone, and has characteristics of sharp force trauma such as "linearity," "a welldefined clean edge," and "a flat smooth cut surface" on macroscopic observation (Boylston, 2000). This cut mark is limited to the posterior surface of the left pubic bone (Figure 5). The maximum length of this cut mark was 8.2 mm and the maximum depth was 1.2 mm when measured in a 3D scanner (Keyence VR-3000) (Figure 6).

The smooth surface of this cut mark was

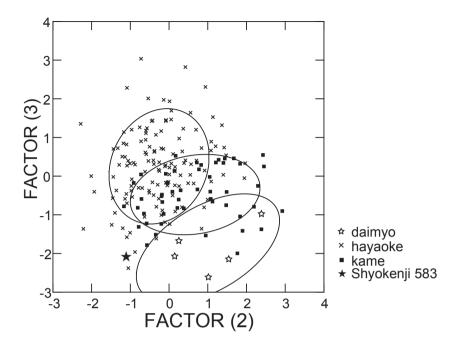

Fig. 3. Plot of the second and third principal component male scores. The ellipses represent the 68.27% confidence interval for each group.



Fig. 4. Photograph of the cut mark at the inferior margin of the pubic symphysis in the left innominate bone.

placed in coronal plane and faced in an almost posterior direction, which indicates that the blade of a sharp instrument was used on this individual to scrape the bone surface downward from the

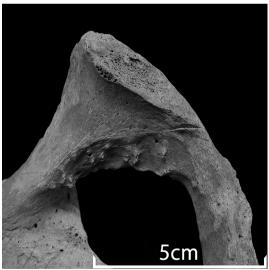

Fig. 5. Posterior view of the left innominate bone.

superior to the inferior. Because it was on the posterior surface of the pubic bone, it was possible that this cut mark was made by the insertion of a sharp instrument from the pelvic cavity side

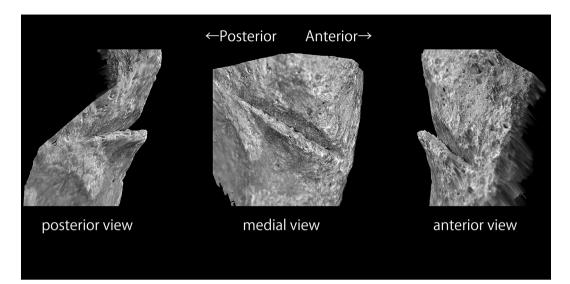

Fig. 6. 3D images of the cut mark reconstructed in Keyence VR-3000.

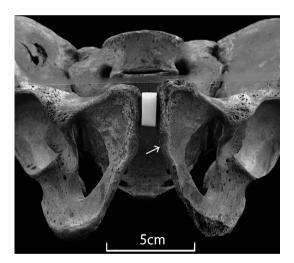

Fig. 7. Anterior view of the reconstructed pelvis. The arrow in the picture shows the position of the cut mark.

after removal of the pelvic viscera as part of a seen in surgical operation, dissection, or mutilation of the corpse. But this is unlikely, considering the lack of other cut marks on this individual and the rarity of surgical operations and dissection in the Edo period. Additionally, this cut mark could not be made by someone's occasional attack from his is locate front in conflict because this wound cannot be

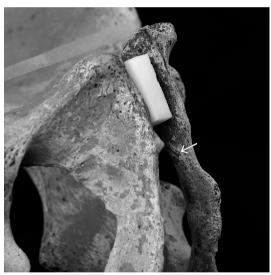

Fig. 8. Right anterior view of the reconstructed pelvis. The arrow in the picture shows the cut mark.

seen in the frontal view of the reconstructed pelvis (Figure 7). Moreover, this is the only cut mark observed in this individual. In case of homicide or mayhem by using sharp-edged weapons, cut marks are often observed on the skull, ribs, and upper extremities. This cut mark is located on the internal surface of the left pubic bone, which is just below the pubic symphysis

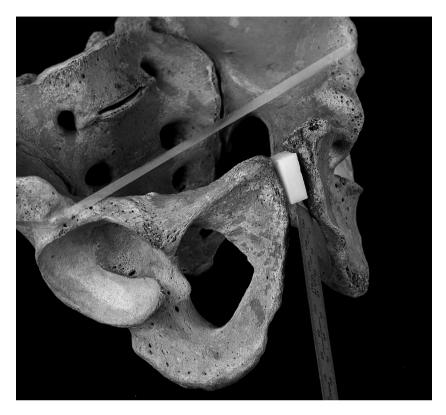

Fig. 9. Illustration for the insertion of thin sharp instrument in the reconstructed pelvis. A steel scale with a breadth of 10 mm was placed its long side on the extension of the long axis of the cut mark and its flat surface on the smooth face of the cut mark.

(Figure 8). This area is considered to be too narrow for a sharp-edged weapon with the width of over 10mm to have been inserted without any damage to the right pubic bone. Therefore, a thin sharp instrument was inserted from the right anterior to the left posterior of this individual as seen in Figure 9, and moved a little from superior to inferior almost along the frontal surface of the body.

At the point of this cut mark, the arcuate pubic ligament attaches. The ischiocavernosus muscle, the left crus of the penis, the sphincter muscle of the urethra, and the transversus perinei profundus muscle are close to this area. And, most importantly, the root of the penis is around this area. A series of cutting movements estimated from the abovementioned cut mark seem to match the penis removal. The specific options that account for the evidence seem to be one of the following: 1) He cut off his penis himself with a thin sharp instrument like a razor or knife in his right hand; 2) Someone cut his penis off while holding it in his or her right hand and sharp instrument in the left hand. In both cases, the force applied to the sharp-edged weapon was strong enough to injure the bone. No trace of healing in this wound indicated that the removal of his penis caused his death or was performed soon after his death.

Interestingly, there are some historical records on the penis removal in the Edo period. Ryoo DOKAKU (了翁道覚, 1630–1707) was a monk of the Obaku sect of Buddhism and a contributor to religious social activities such as education, culture, social welfare, and public utilities. Legend has it that he cut off his own penis in order to escape all carnal desires (Kimura, 2007). The penis removal was performed as a surgical operation (penectomy) for patients with syphilis by Hanaoka Seishu (華岡青洲, 1760-1835) and his disciples (Kure, 1971; Matsuki, 1996). Moreover two incidents regarding the removal of penis where two wives cut off those of their husbands were reported in "Wagakoromo (我衣)," written by Kato Ebian (加藤曳尾 庵, 1763-?) (Tanigawa, 1971) and "Fujioka-va nikki (藤岡屋日記)" written by Sudo Yoshizo (須藤由蔵. 1793-?) (Suzuki and Koike. 1989). Thus, it is possible that the cut mark observed in No. 583 was caused by the penis removal in the Edo period. This is the first report strongly suggesting the penis removal in Japanese skeletal remains.

Acknowledgements

I would like to thank Dr. R. T. Kono, the National Museum of Nature and Science, for her help for VR-3000. I wish to thank Dr. N. Adachi, Professor of the Department of Legal Medicine, University of Yamanashi Interdisciplinary Graduate School of Medicine and Engineering. This research is supported by JSPS KAKENHI, Grant Number 15K07242.

References

- Boylston A. (2000) Evidence for Weapon-related Trauma in British Archaeological Samples. In: Cox M. and Mays S. (eds.), Human Osteology in Archaeology and Forensic Science. Cambridge University Press, Cambridge, pp. 357–380.
- Brooks S. and Suchey J.M. (1990) Skeletal age determination based on the os pubis: a comparison of the Acsadi–Nemeskeri and Suchey–Brooks methods. Human Evolution, 5: 227–238.
- Kimura T. (2007) Syoki Obaku ha no sou tachi (Biographies of the monks in the early Obaku sect). Syunbun sya (in Japanese).
- Kure S. (1971) Hanaoka Seisyu Snsei oyobi so Geka

(Biography of Dr. Hanaoka Seisyu and reports of his surgical operation). Sibunkaku Syupan (in Japanese).

- Matsui T. (1942) An anthropological study of Japanese skeletons, regarding vertebrae. Kaibogaku Zassi, 19: 427–460 (in Japanese).
- Morimoto I. (1987) Note on the Technique of Decapitation in Medieval Japan. Journal of the Anthropological Society of Nippon, 95: 477–486.
- Morimoto I. and Hirata K. (1992) A Decapitated Human Skull from Medieval Kamakura. Journal of the Anthropological Society of Nippon, 100: 349–358.
- Sakaue K. (2010) A Case Report of Human Skeletal Remains Performed "Tameshi-giri (Test Cutting with a Japanese sword)". Bulletin of National Museum Nature and Science Series D, 36: 27–36.
- Sakaue K. (2012) Craniofacial variations among the common people of the Edo period. Bulletin of National Museum Nature and Science, Tokyo, Ser. D, 38, 39–49.
- Matsuki A. (1996) Hanaoka Seisyu no masui no fukyunituite—Fukui han Hashimoto Sanai ni yoru syujyutusyourei no kento (Spread of Hanaoka's method of general anesthesia with Mafutsu-san—A discussion of surgical operations by Sanai Hashimoto). Nippon ishigaku zashi 42: 289–302 (in Japanese with English summary)
- Suzuki T. and Koike A. (1989) Kinsei Syomin Seikatu Siryo Fujioka-ya nikki6 (Documents of the lives of recent common people, the diary of Fujioka-ya volume 6). Sanichi syobou (in Japanese).
- Systat Software, Inc. (2009) SYSTAT 13: Chicago, IL, USA.
- Tanigawa A. (2004) edo no haka no maisousisetu to hukusouhin (Burial facilities and accessories in the graves of the Edo period). Edo iseki kennkyuukai (ed.), Haka to Maisou to Edo- jidai. Yoshikawakoubunnkann, Co. Ltd., Tokyo, pp. 224–250 (in Japanese).
- Tanigawa K. (1971) Nihon Syomin Seikatu Siryo Syusei 15 Kan, Toshifuzoku (Documents of the lives of recent common people in Japan, vol. 15, Customs in Cities), Sanichi syobou (in Japanese).
- Taisei Engineering Co., Ltd (2005) Kensyutusareta Ikou to Ibutu (Detected relics and remains) In: Taisei Engineering Co., Ltd. (ed.), Sugenji Syoukenji Ato, Meiji-Jingu, Tokyo, pp. 22–143 (in Japanese).
- Takeuchi S. (1980) A study of the number of Japanese vertebrae. Jikeikai Medical Journal, 95: 584–597 (in Japanese with English summary).